

**McLaren Flint**  
 Flint, Michigan  
 Endobronchial Ultrasound (EBUS) Report

Date: \_\_\_\_\_ Physician: \_\_\_\_\_

**1R Mediastinal Node**

M: \_\_\_\_\_  
 P: \_\_\_\_\_  
 T: \_\_\_\_\_

**2R Upper Paratracheal Node**

M: \_\_\_\_\_  
 P: \_\_\_\_\_  
 T: \_\_\_\_\_

**4R Lower Paratracheal Node**

M: \_\_\_\_\_  
 P: \_\_\_\_\_  
 T: \_\_\_\_\_

**10R Hilar Node**

M: \_\_\_\_\_  
 P: \_\_\_\_\_  
 T: \_\_\_\_\_

**11R Interlobar Node**

M: \_\_\_\_\_  
 P: \_\_\_\_\_  
 T: \_\_\_\_\_

**12R Segmental Node**

M: \_\_\_\_\_  
 P: \_\_\_\_\_  
 T: \_\_\_\_\_

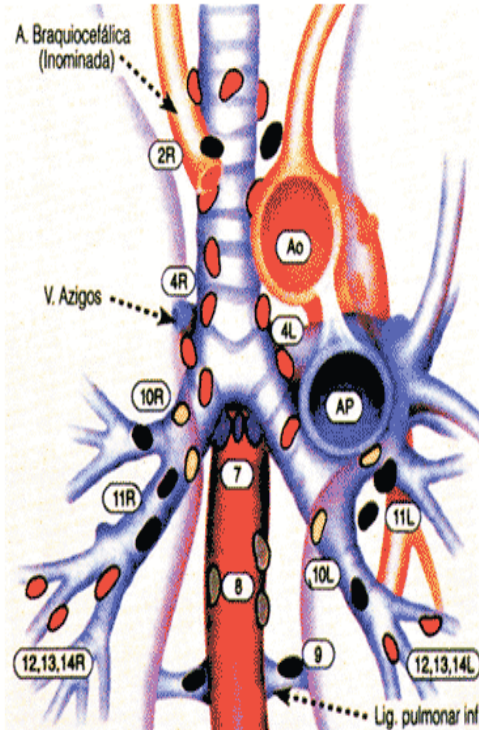

Figure 1. Lymph node stations according to the American Thoracic Society mapping scheme

**1L Mediastinal Node**

M: \_\_\_\_\_  
 P: \_\_\_\_\_  
 T: \_\_\_\_\_

**2L Upper Paratracheal Node**

M: \_\_\_\_\_  
 P: \_\_\_\_\_  
 T: \_\_\_\_\_

**4L Lower Paratracheal Node**

M: \_\_\_\_\_  
 P: \_\_\_\_\_  
 T: \_\_\_\_\_

**10L Hilar Node**

M: \_\_\_\_\_  
 P: \_\_\_\_\_  
 T: \_\_\_\_\_

**11L Interlobar Node**

M: \_\_\_\_\_  
 P: \_\_\_\_\_  
 T: \_\_\_\_\_

**12L Segmental Node**

M: \_\_\_\_\_  
 P: \_\_\_\_\_  
 T: \_\_\_\_\_

**7 Subcarinal Node**

M: \_\_\_\_\_  
 P: \_\_\_\_\_  
 T: \_\_\_\_\_

**8 Paraesophageal**

M: \_\_\_\_\_  
 P: \_\_\_\_\_  
 T: \_\_\_\_\_

Key:	M = Measurement	P = Number of passes	T = Time
------	-----------------	----------------------	----------

Airway findings: \_\_\_\_\_  
 \_\_\_\_\_  
 \_\_\_\_\_

Patient's Clinical History: \_\_\_\_\_  
 \_\_\_\_\_  
 \_\_\_\_\_

Clinical Differential Diagnosis: \_\_\_\_\_  
 \_\_\_\_\_  
 \_\_\_\_\_

Physician Signature \_\_\_\_\_ Date \_\_\_\_\_ Time \_\_\_\_\_

White Copy: Chart Yellow Copy: Cytology  
 Pink Copy: Department

**Endobronchial Ultrasound  
 (EBUS) Report**

17794 Rev. 5/16



260b

PT.

MR.#/RM.

DR.